

Key Opinion Leader Forum 4: PAD Acute Limb Ischaemia

Maria Antonella Ruffino, MD, EBIR, FCIRSE

Interventional Radiology Department

Imaging Institute of Southern Switzerland

Centro Vascolare Ticino

EOC – Ente Ospedaliero Cantonale

Lugano, Switzerland



CASE 4

Male, 87 y.o

2015: prostatic cancer GS 3+4 – RT

Right hemiparesis (cervical myelopathy,
spondyloarthritis)

2009: Colon ca. pT3pN0 G2
Left hemicolectomy

Thrombocytopenia: 30g/L

Acute onset of left lower limb pain
No pulses on the left
No sensitivity neither motility

THERAPY:

Prednison 75 mg/die

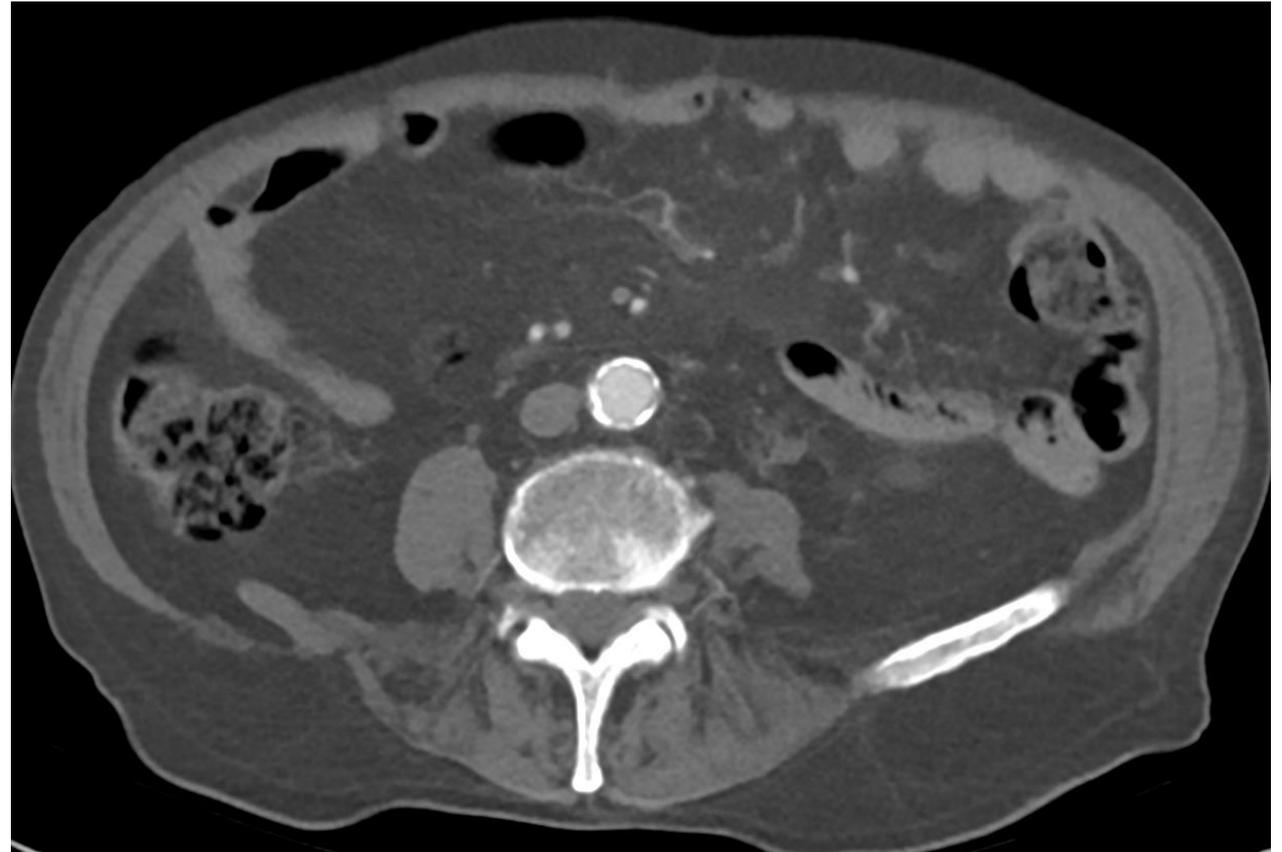

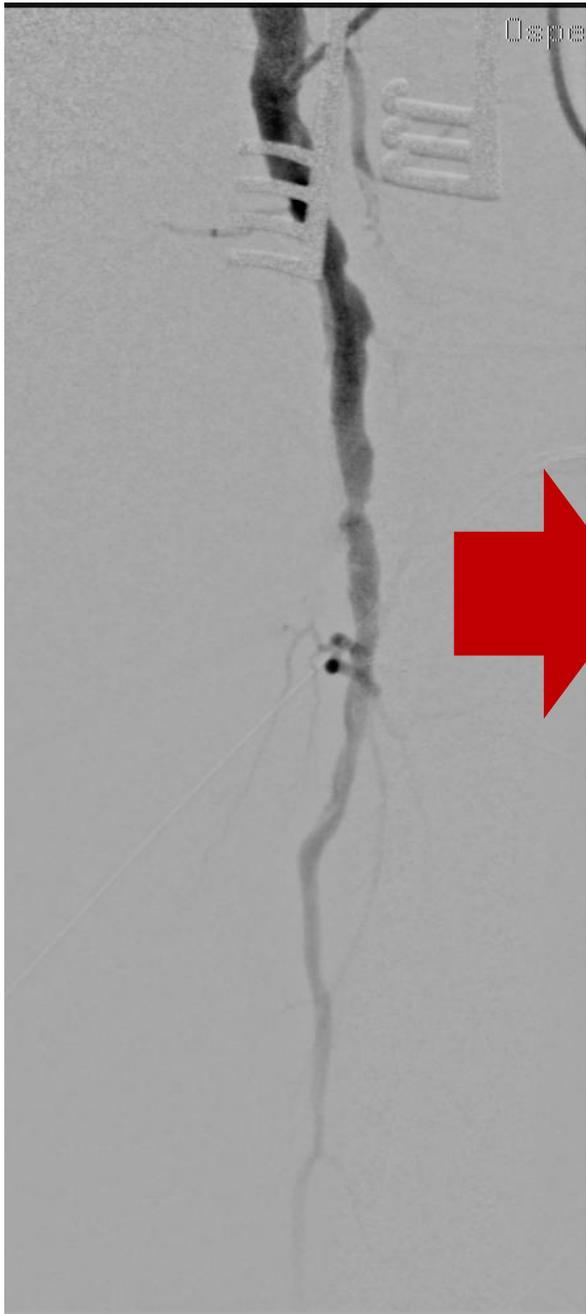

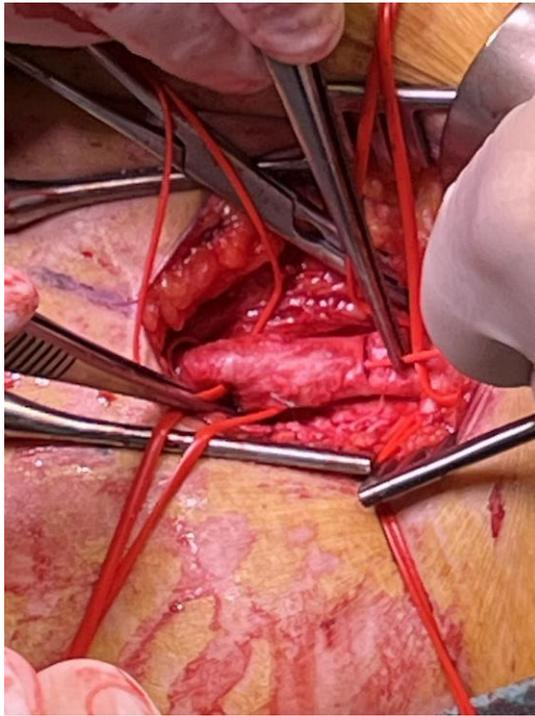

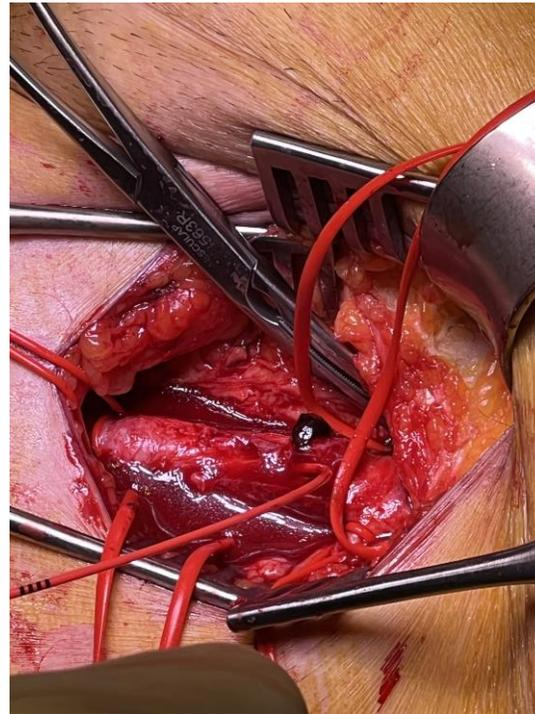

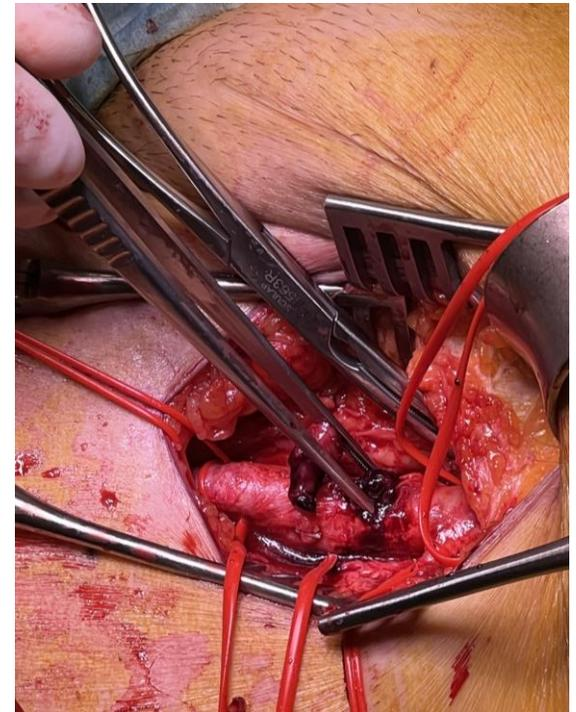

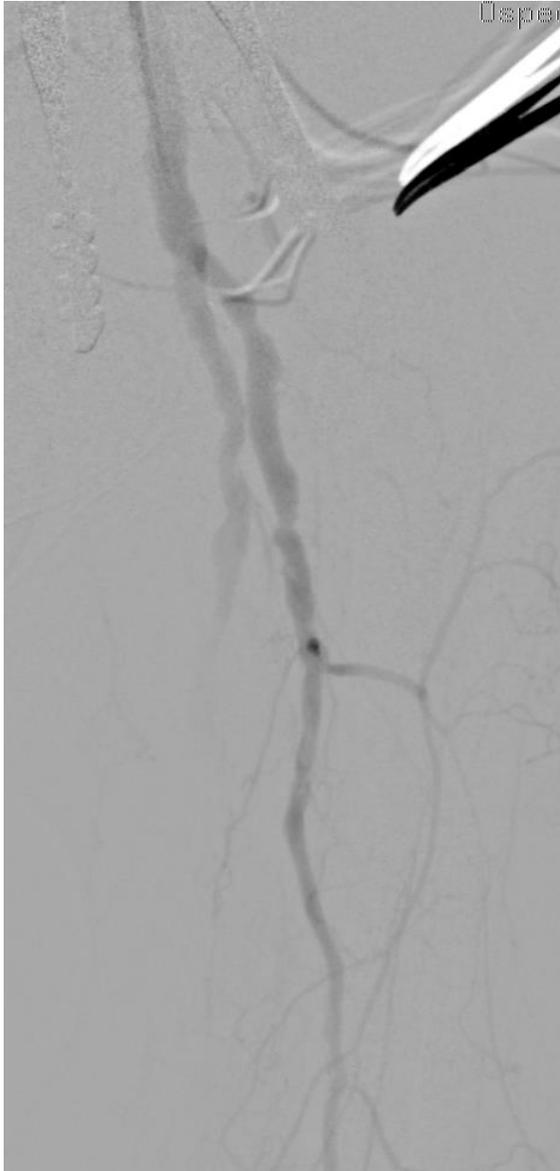

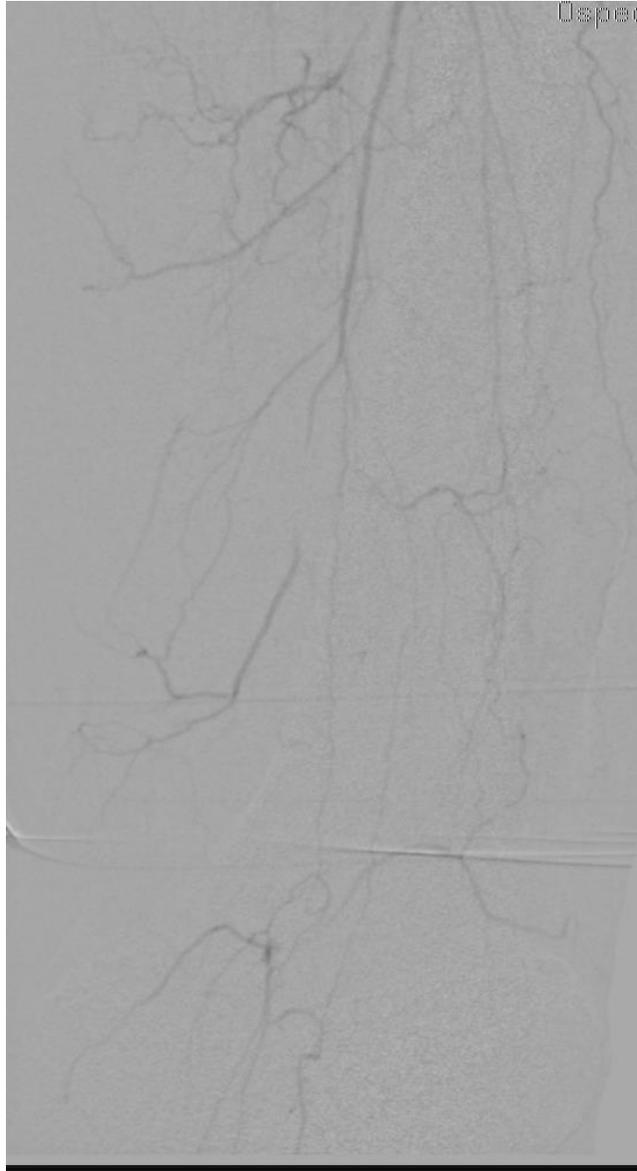

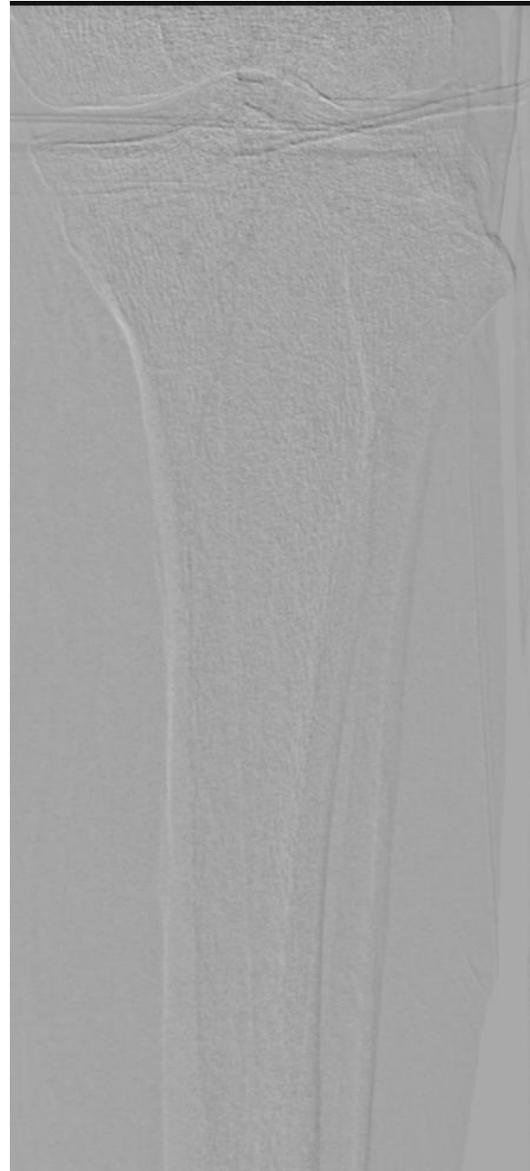

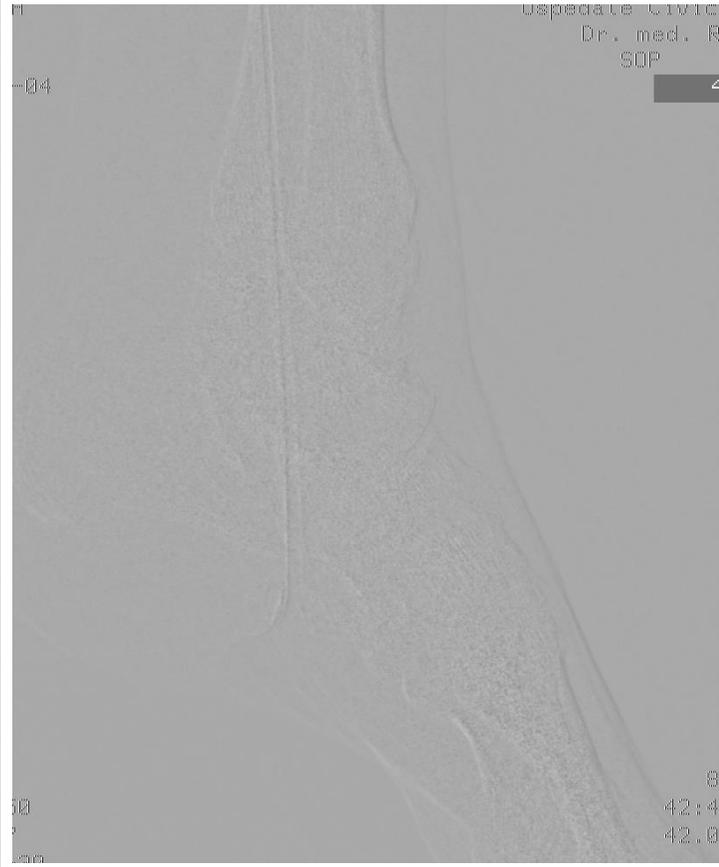

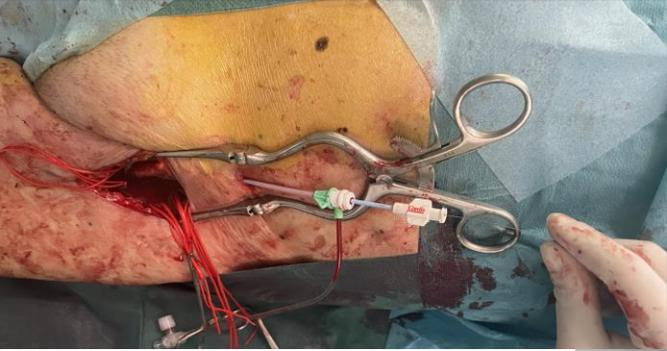

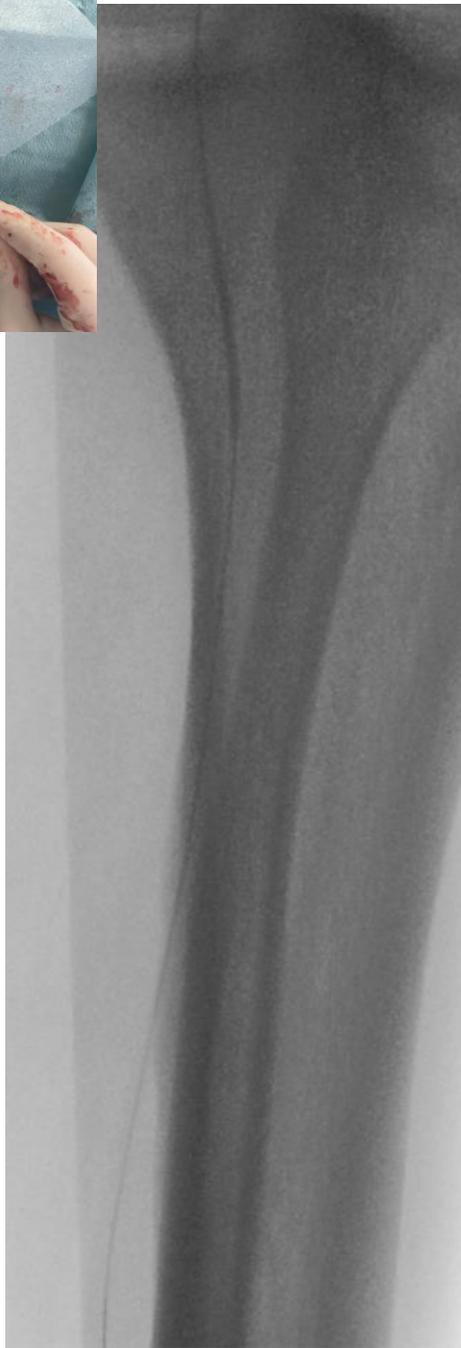

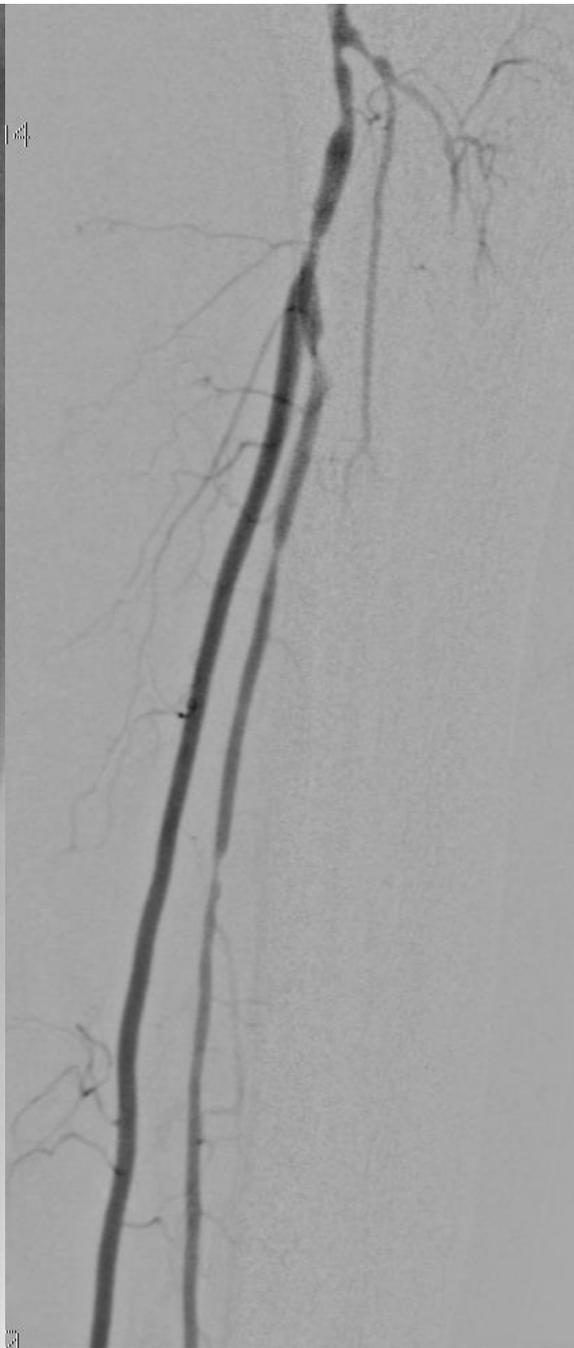

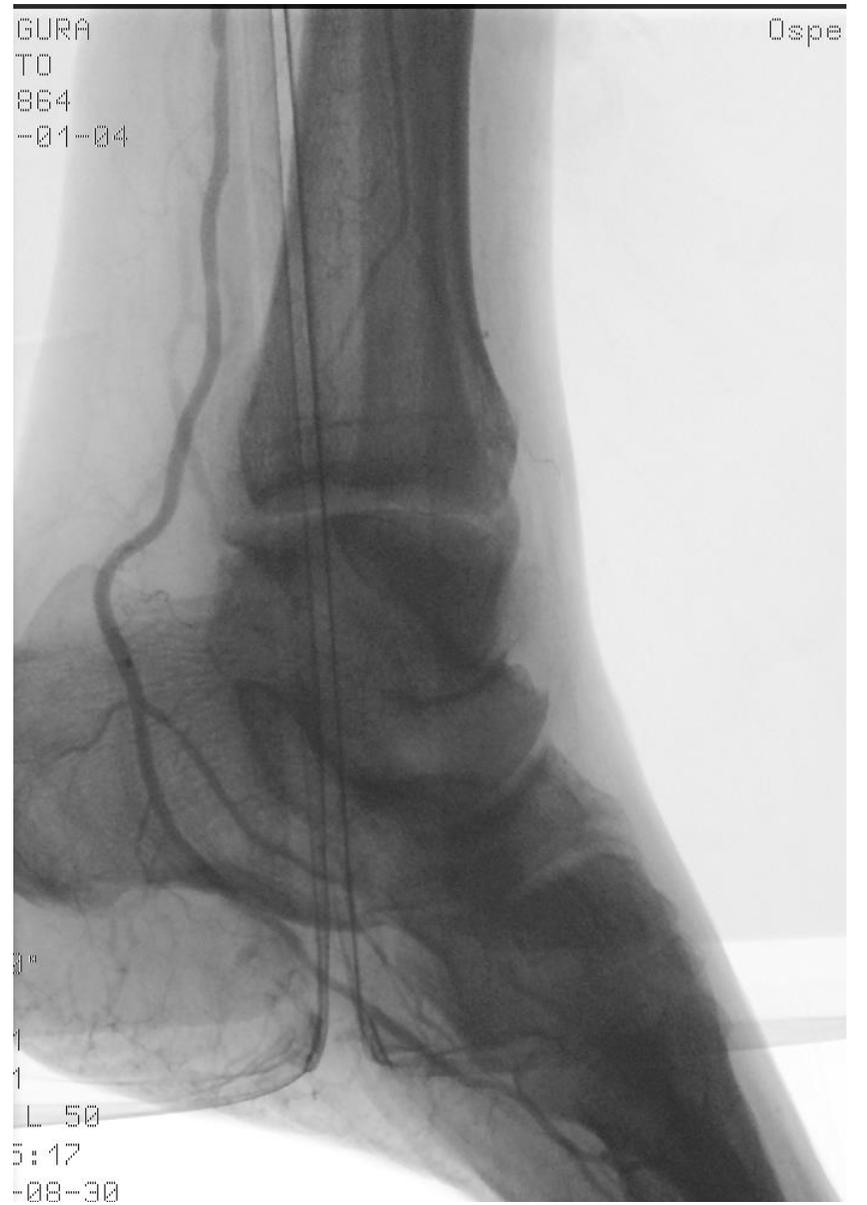

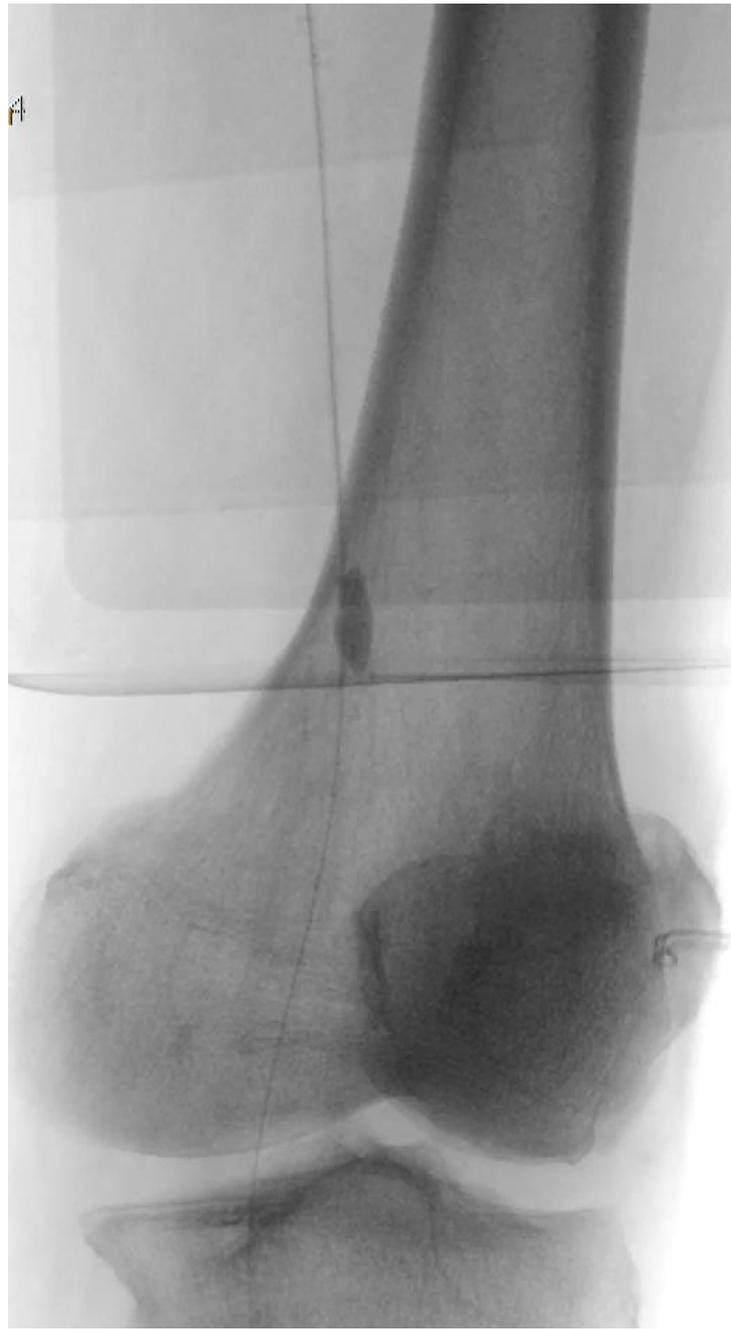

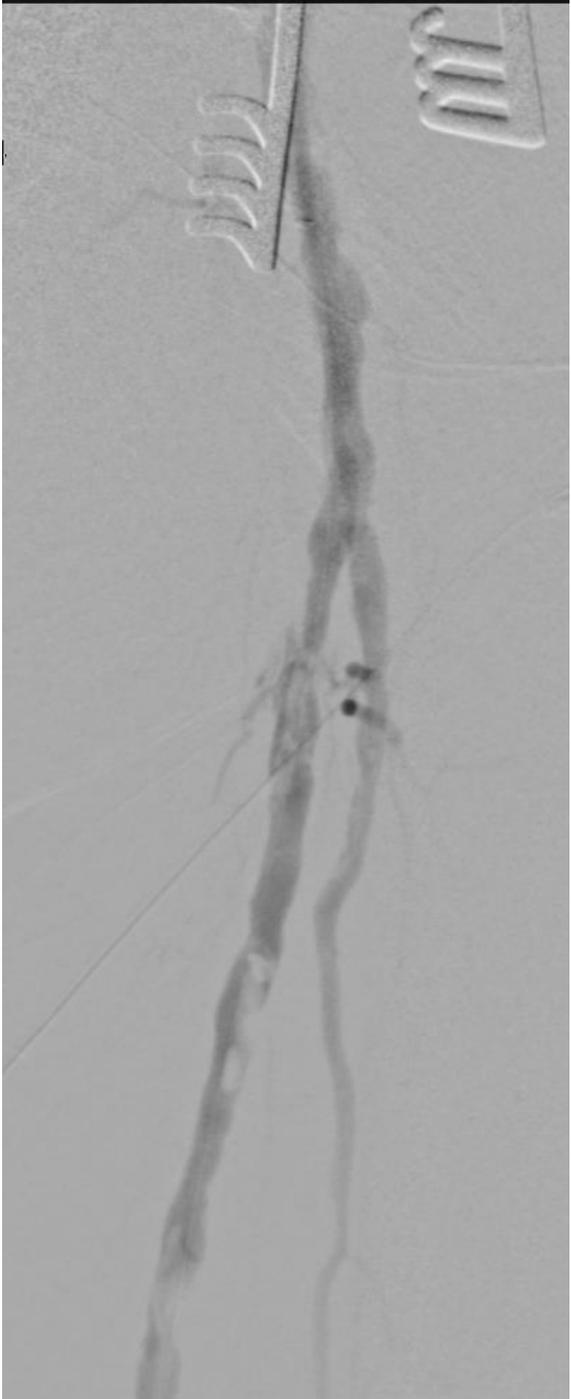

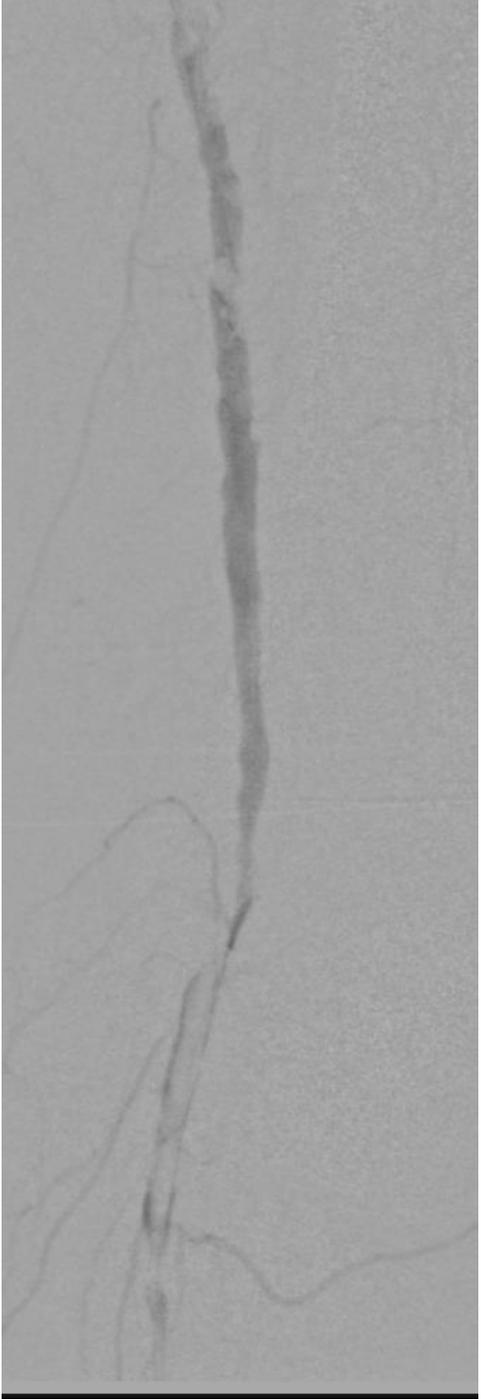

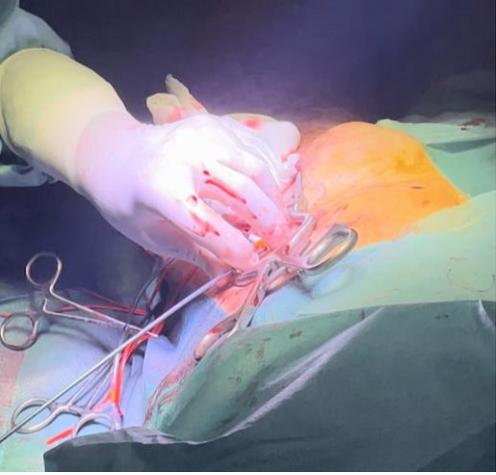

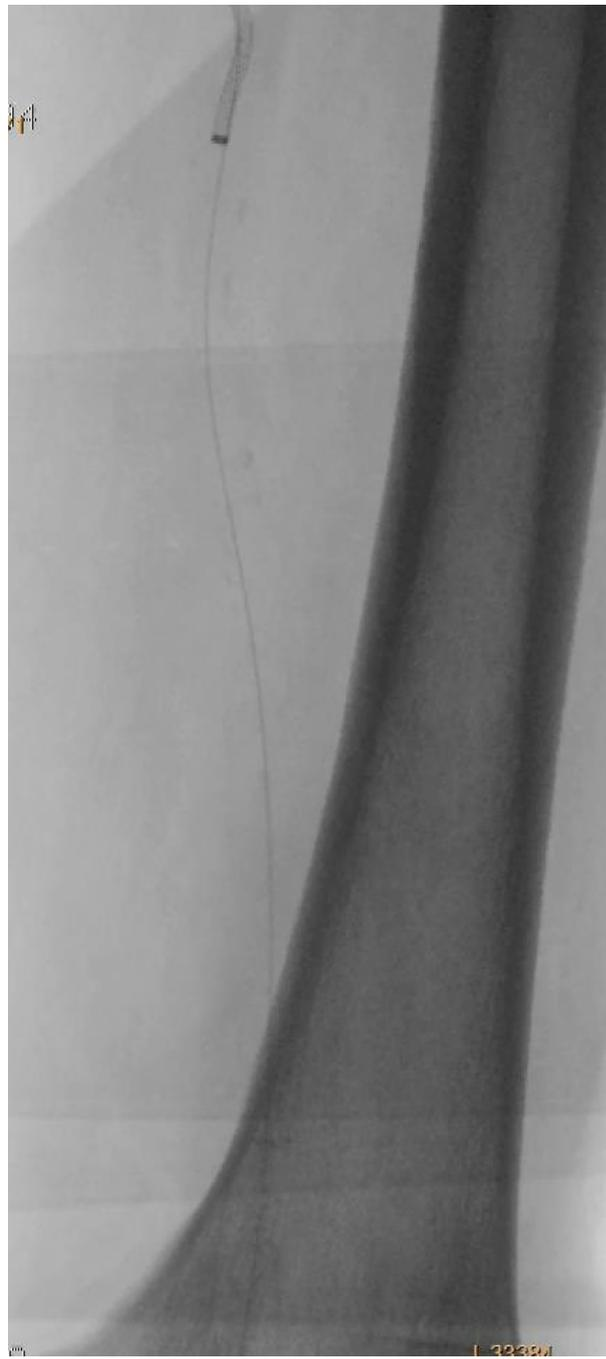

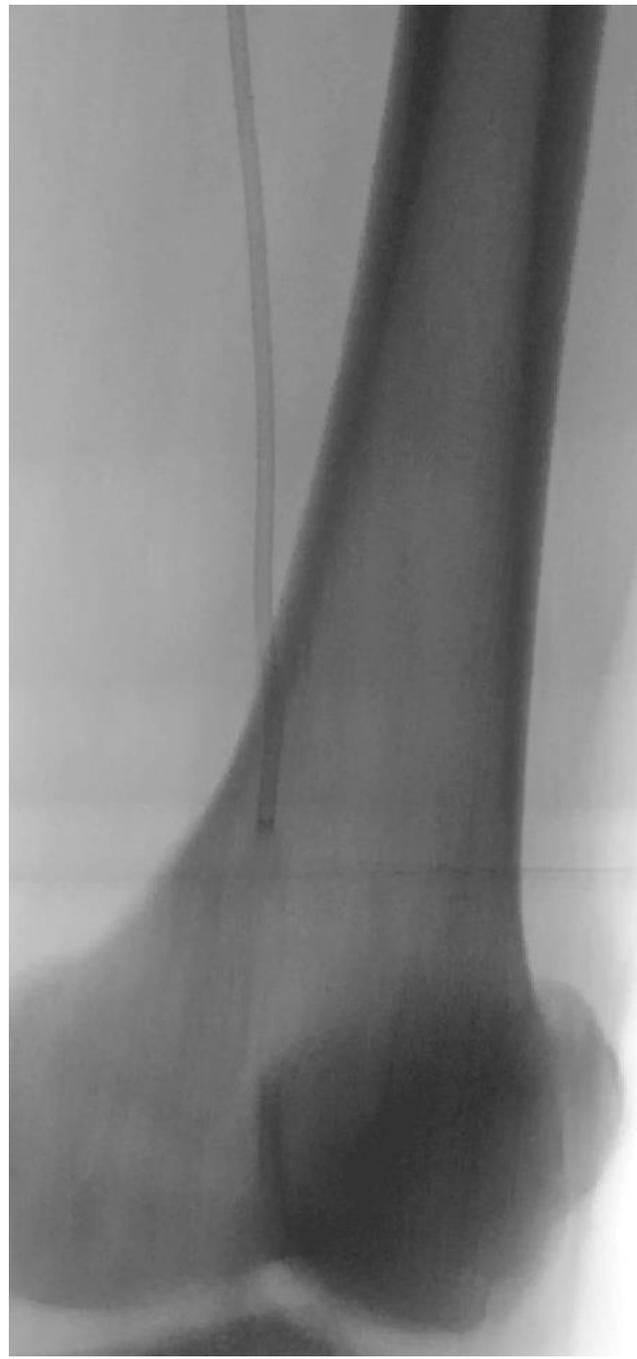

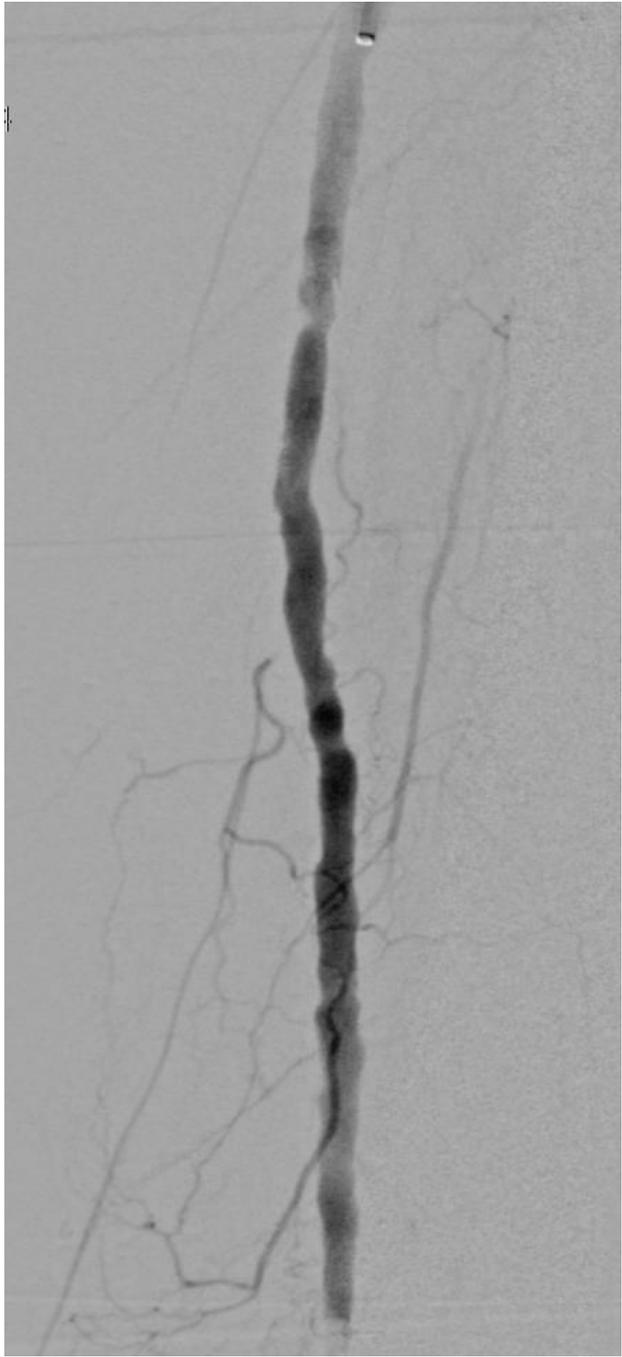

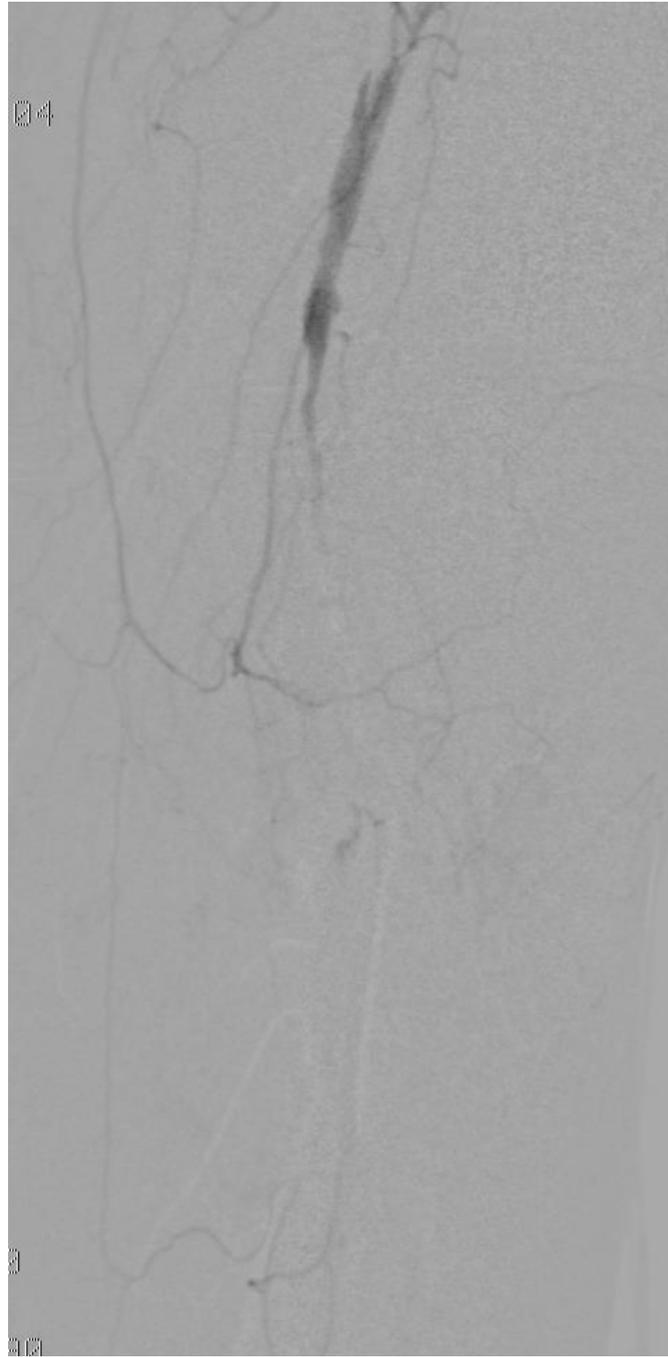

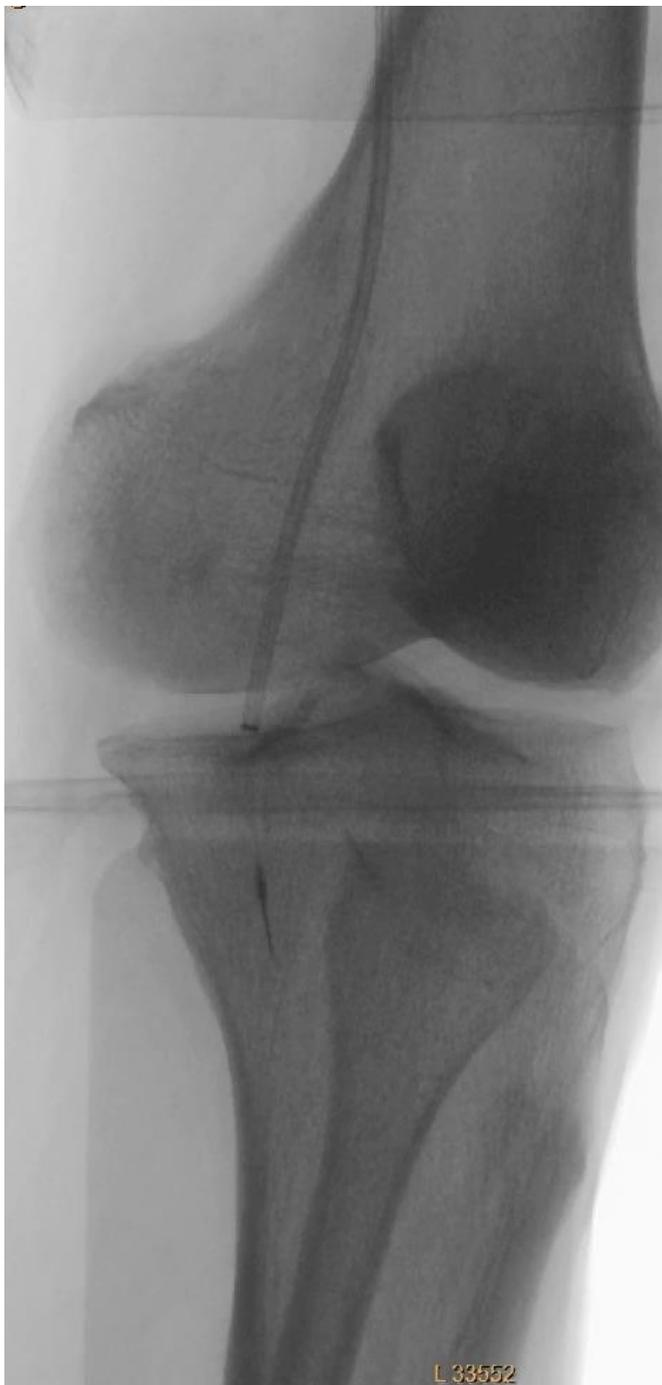

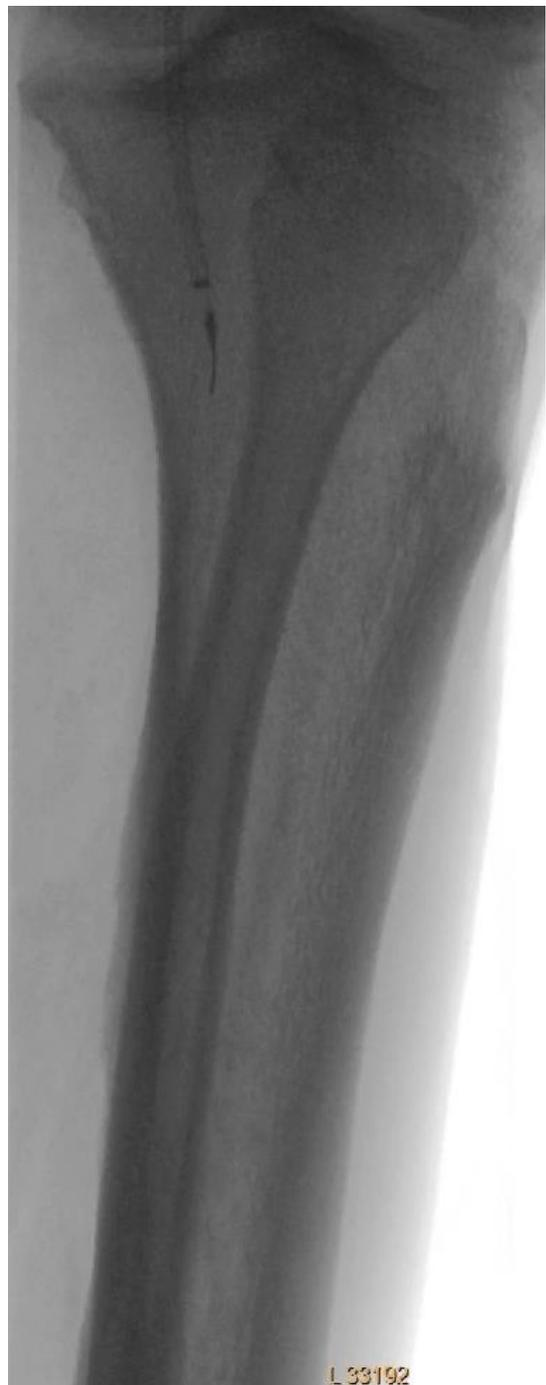

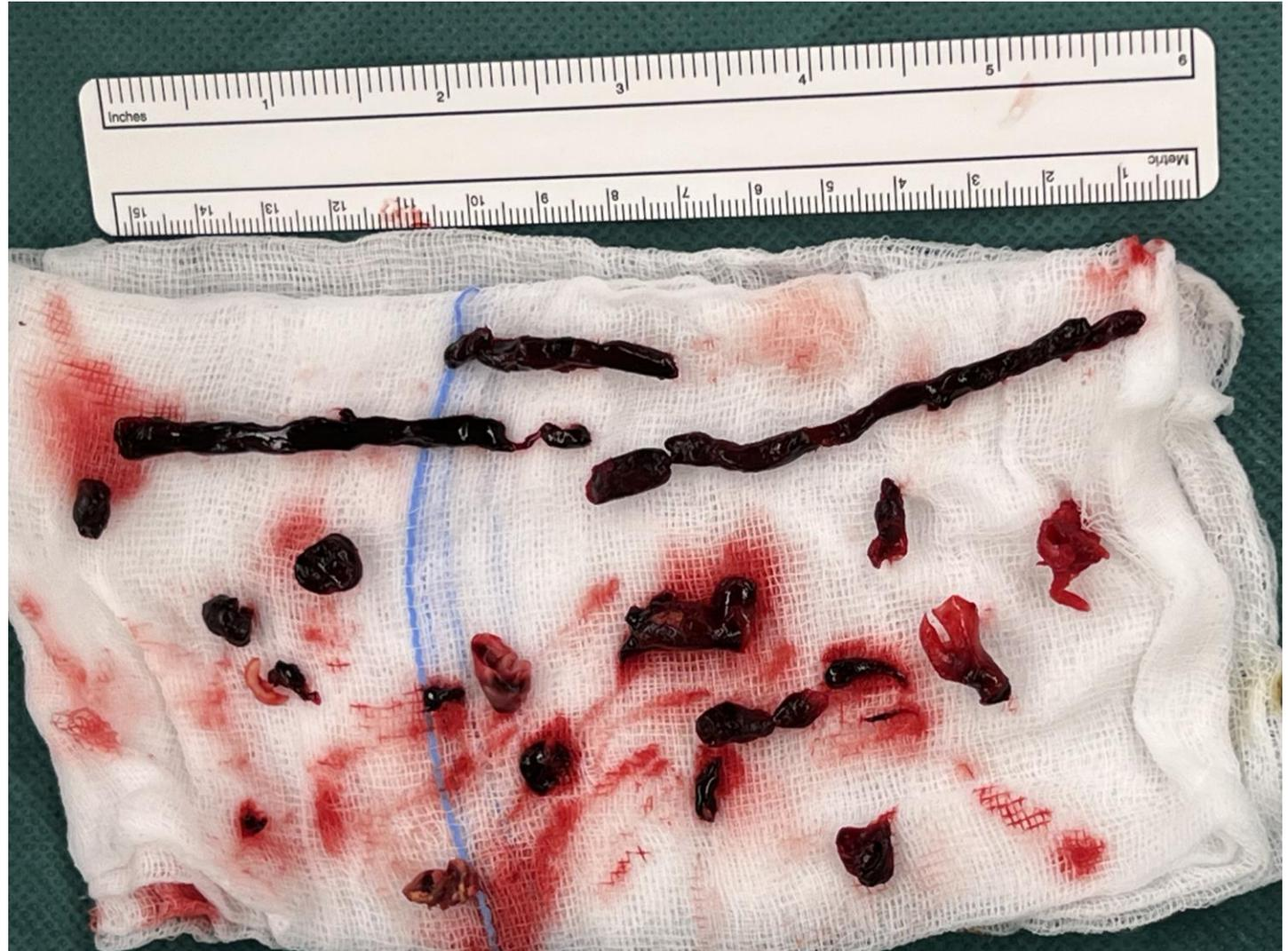

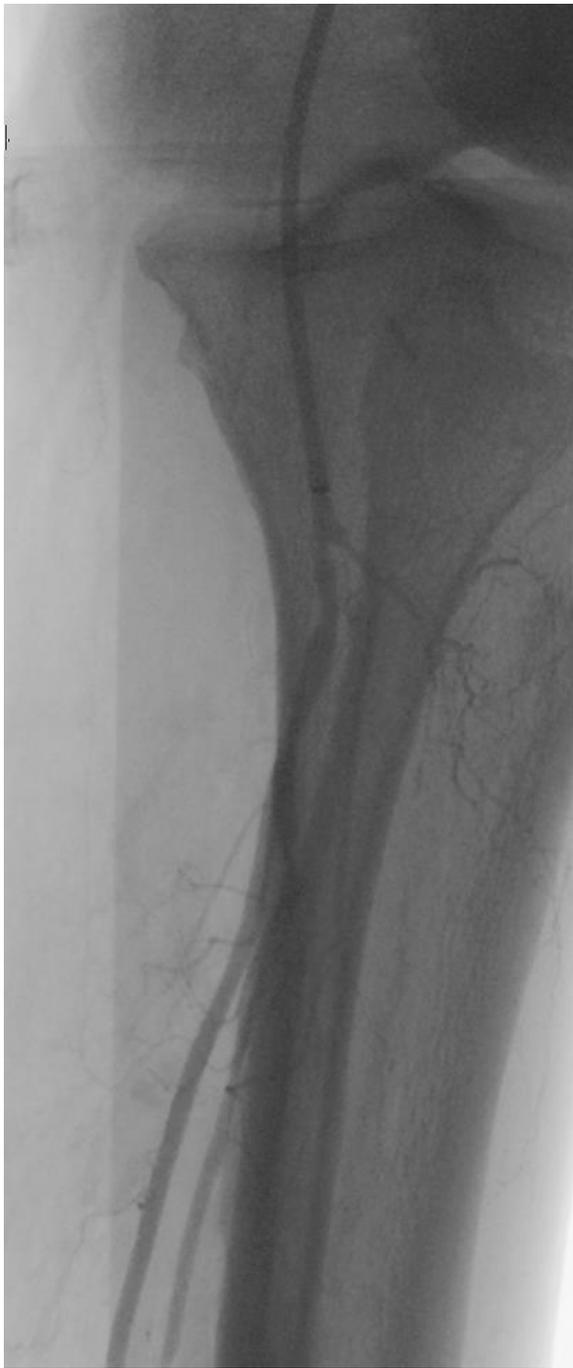

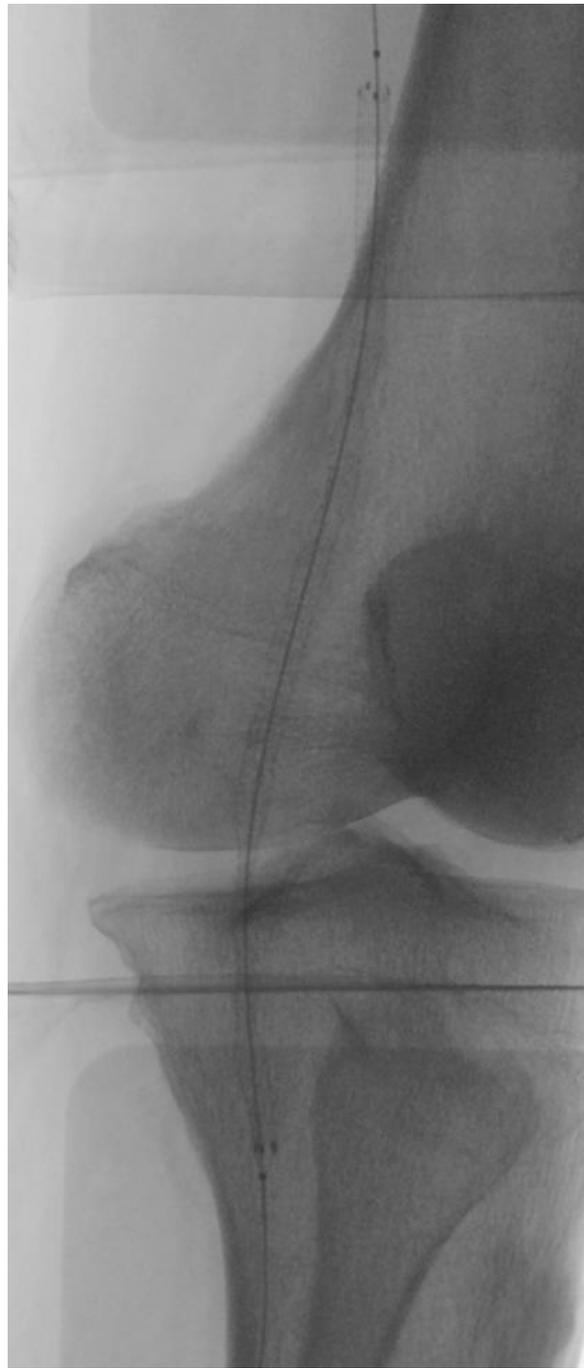

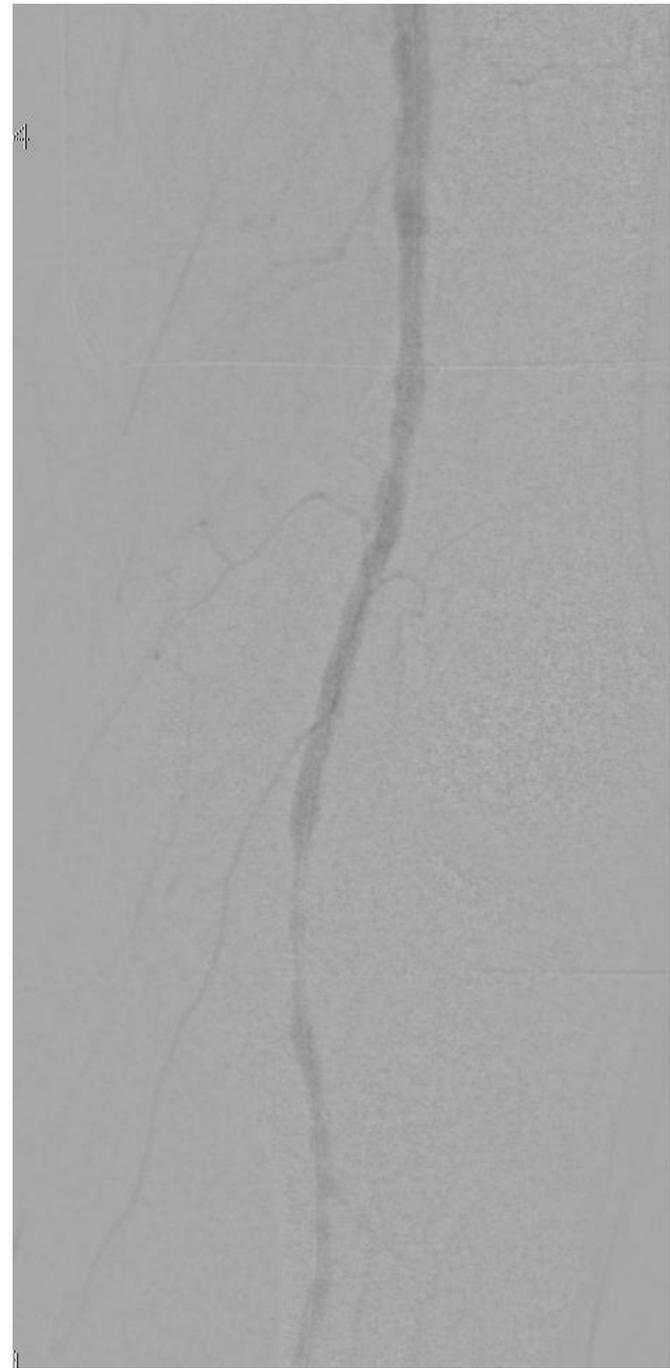

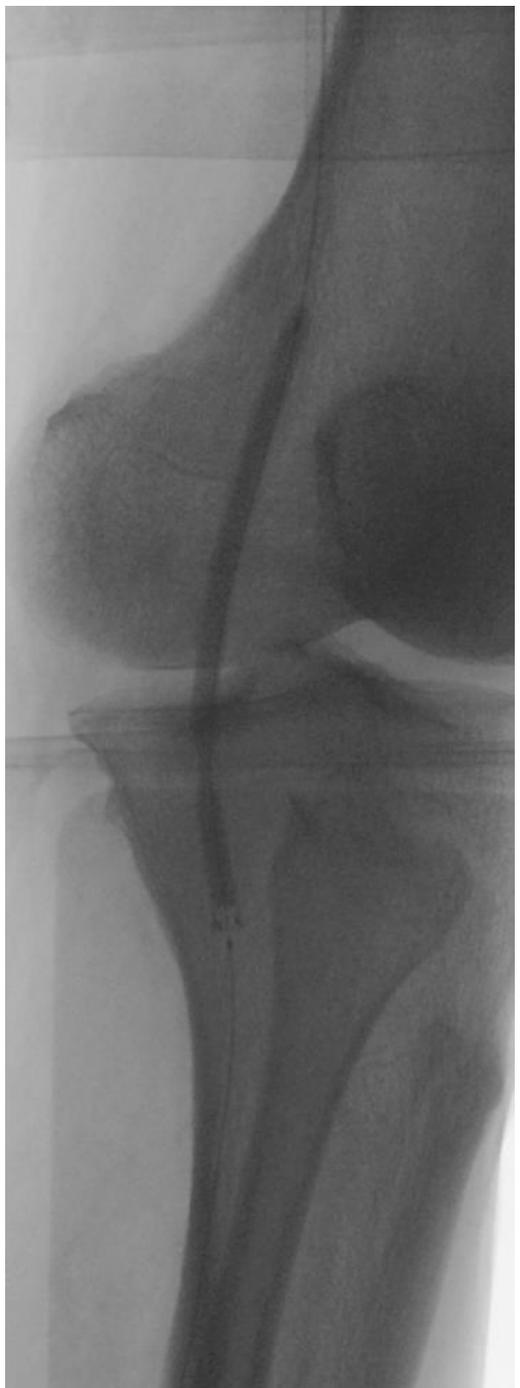

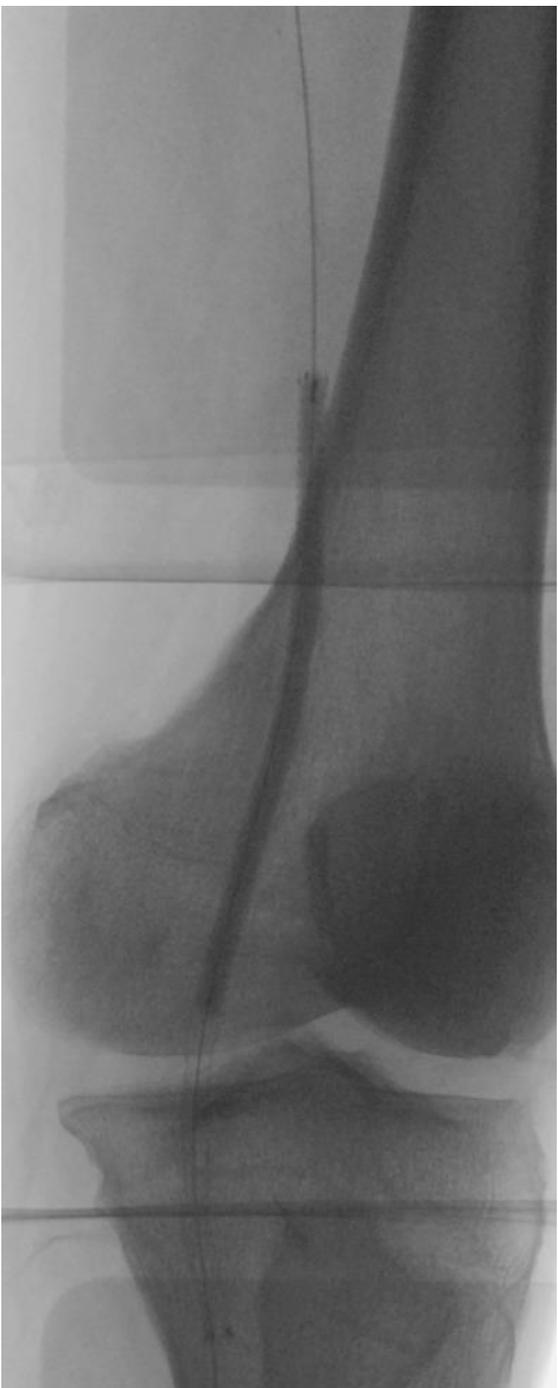

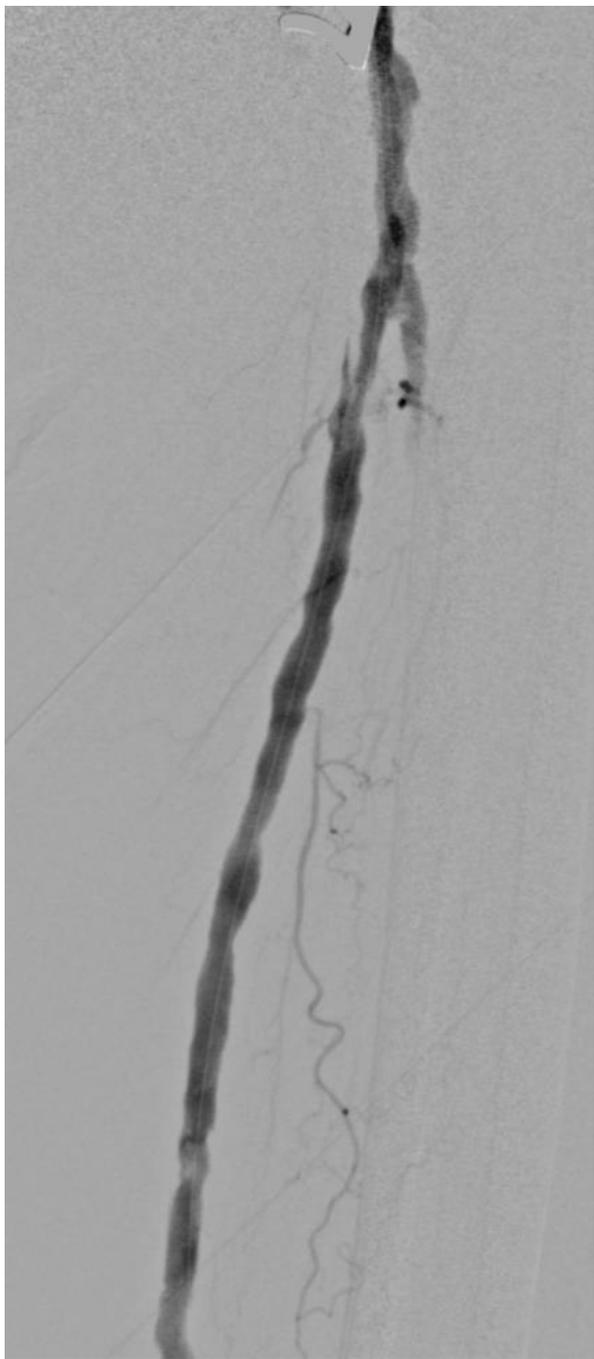

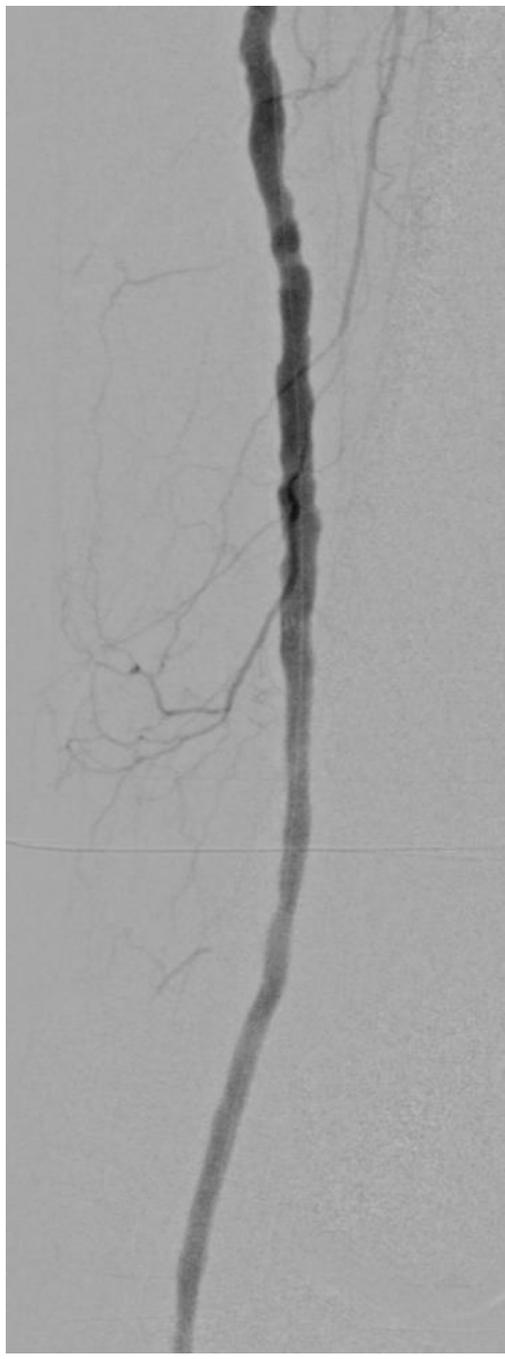

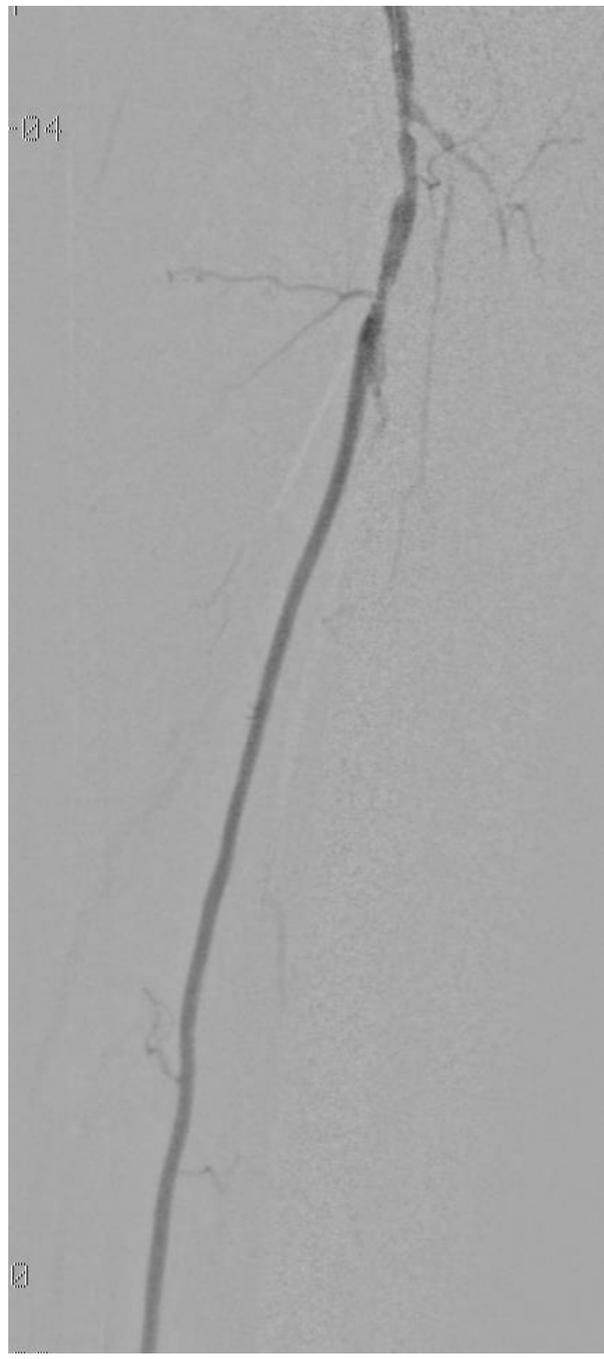

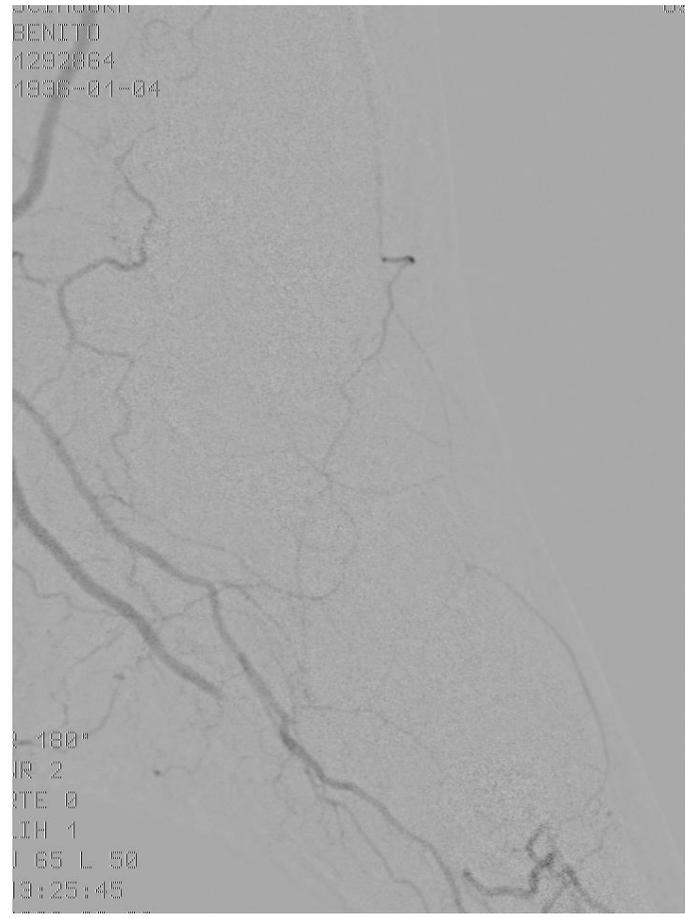

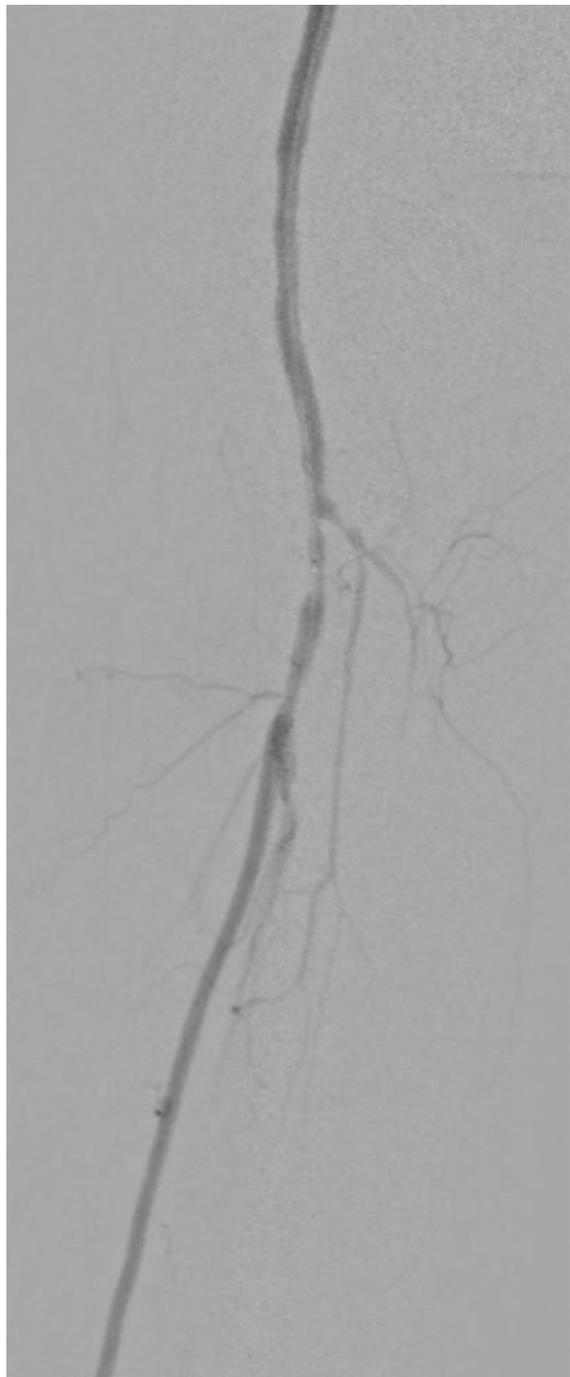

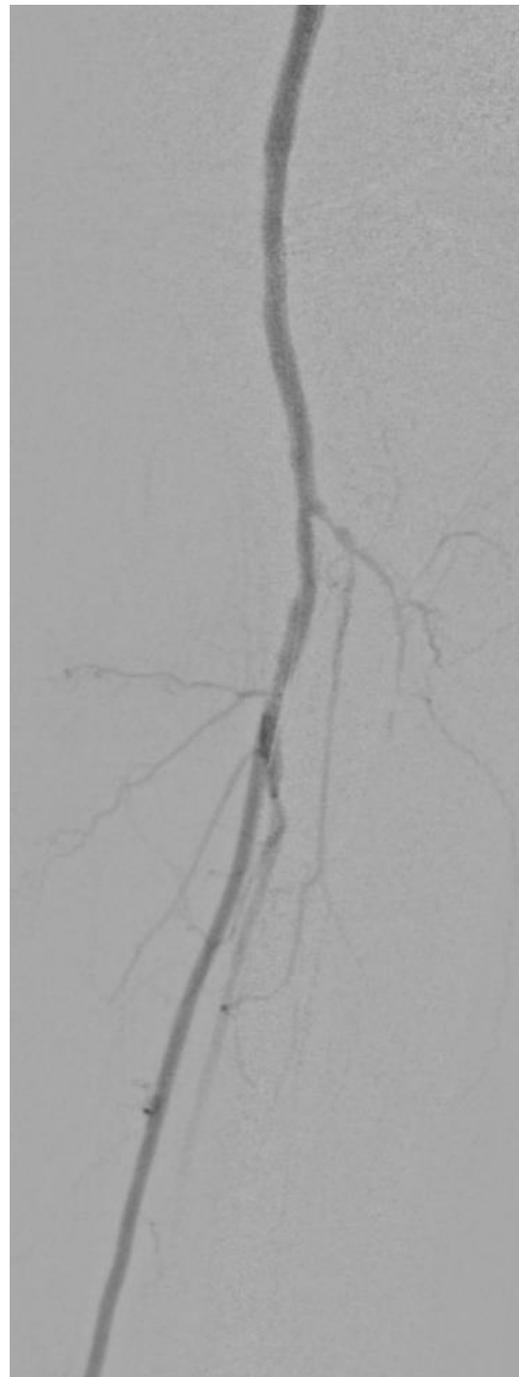

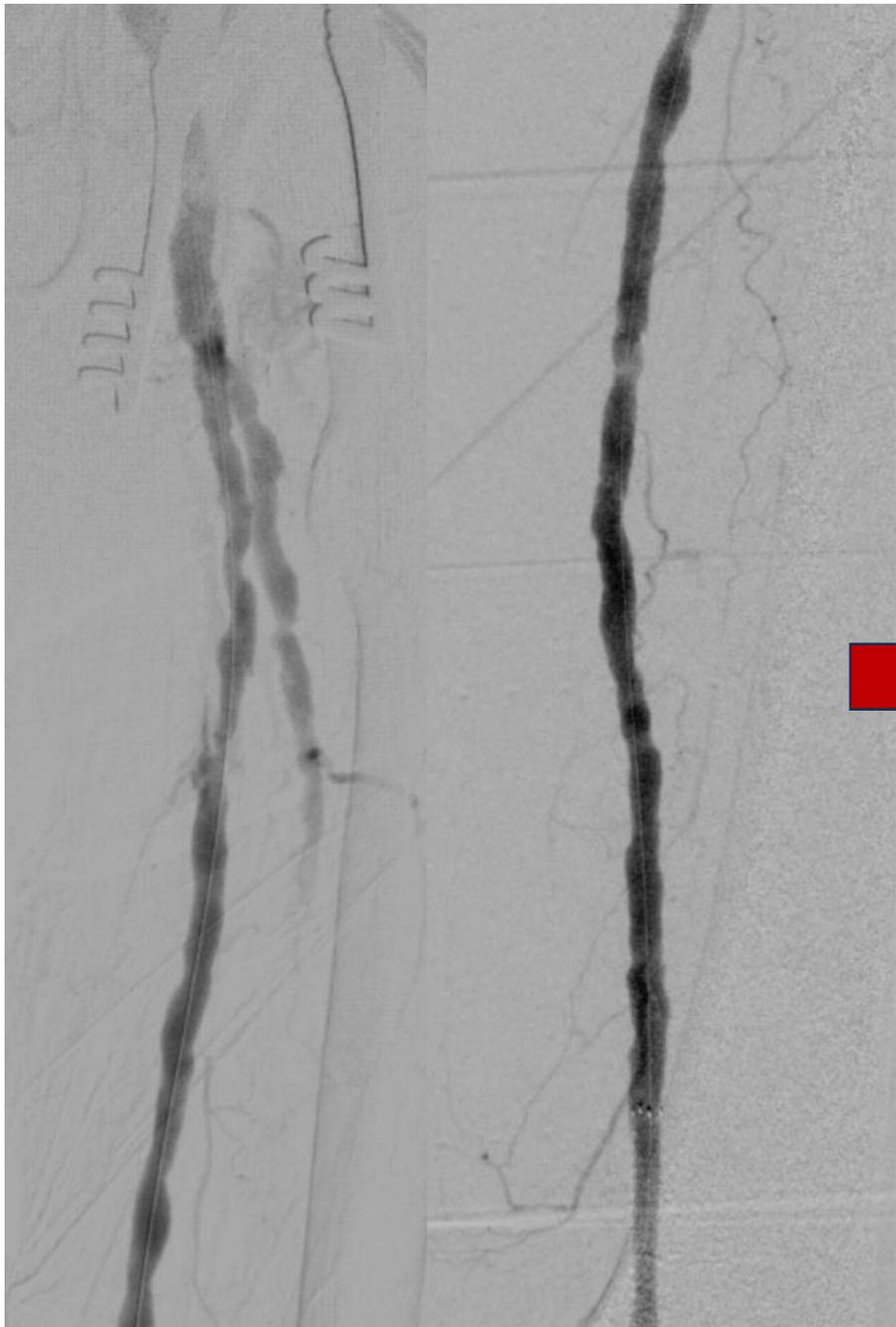

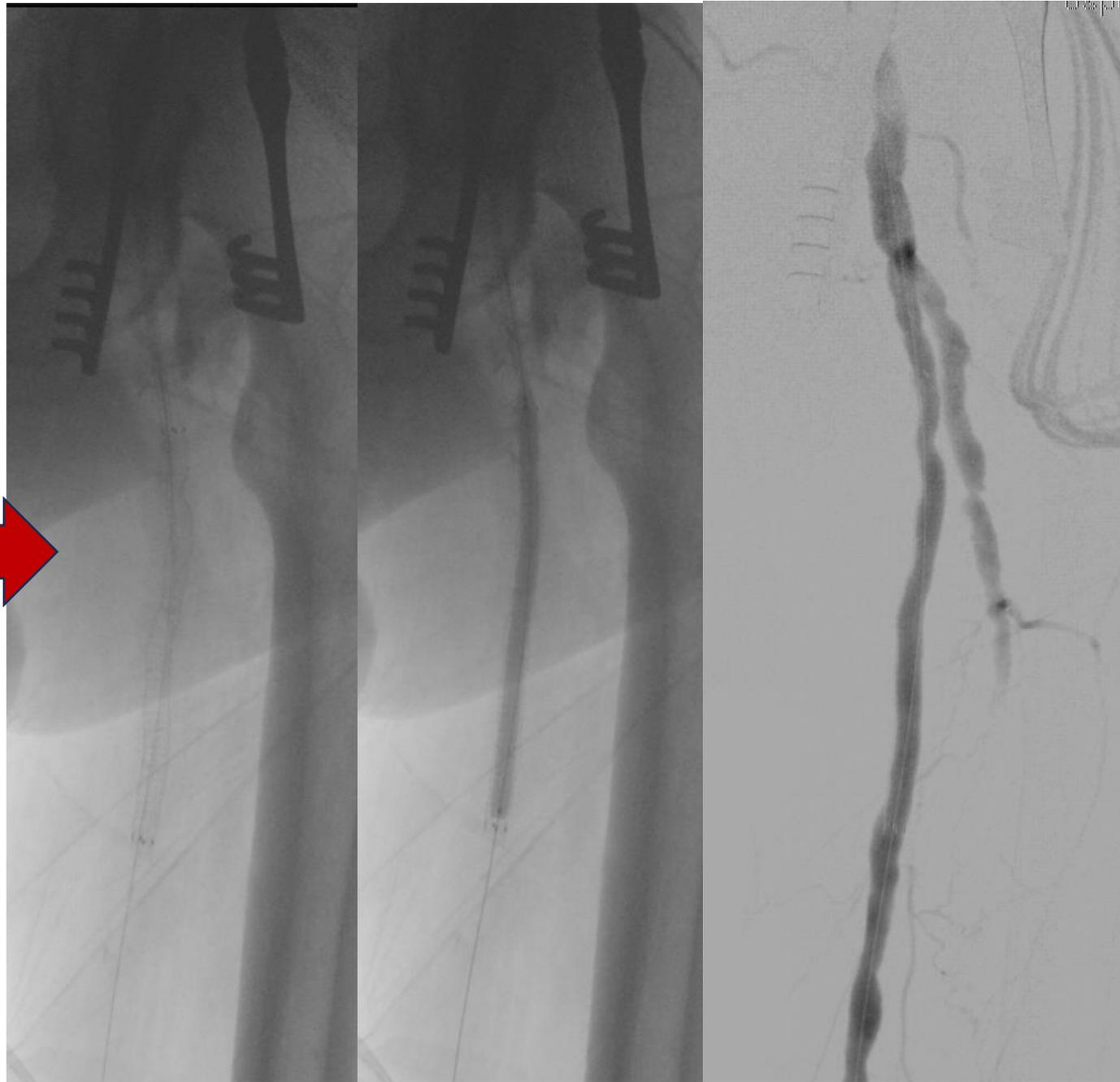

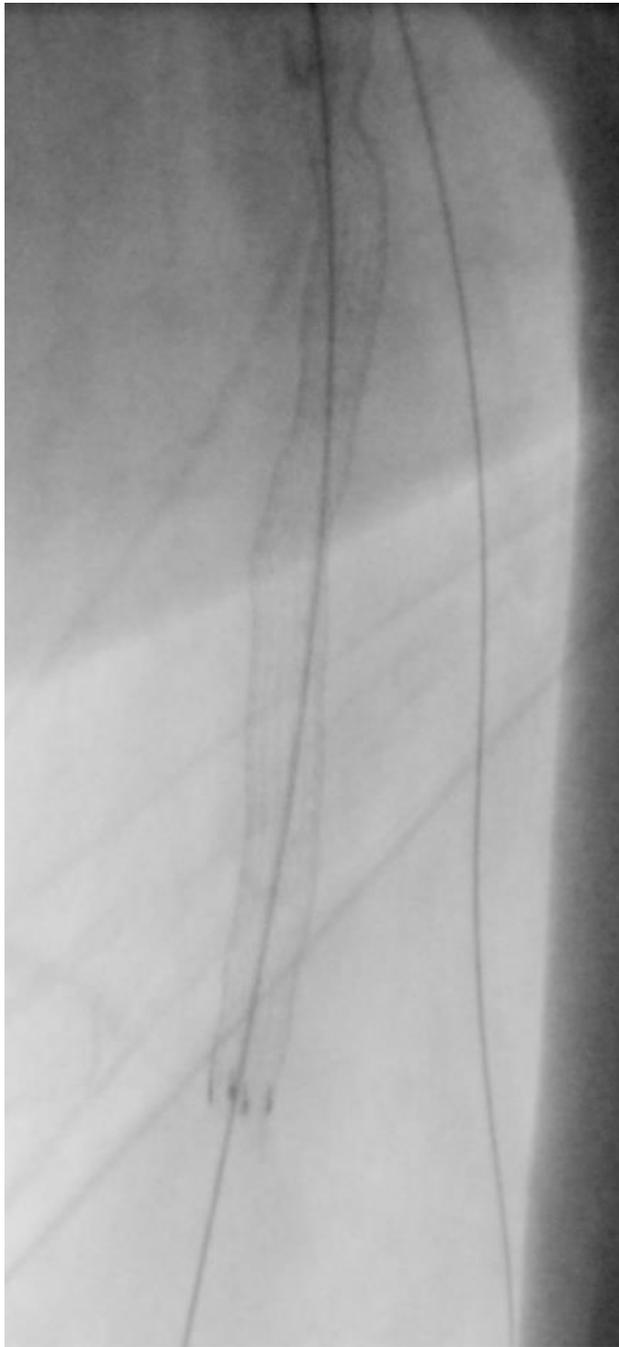

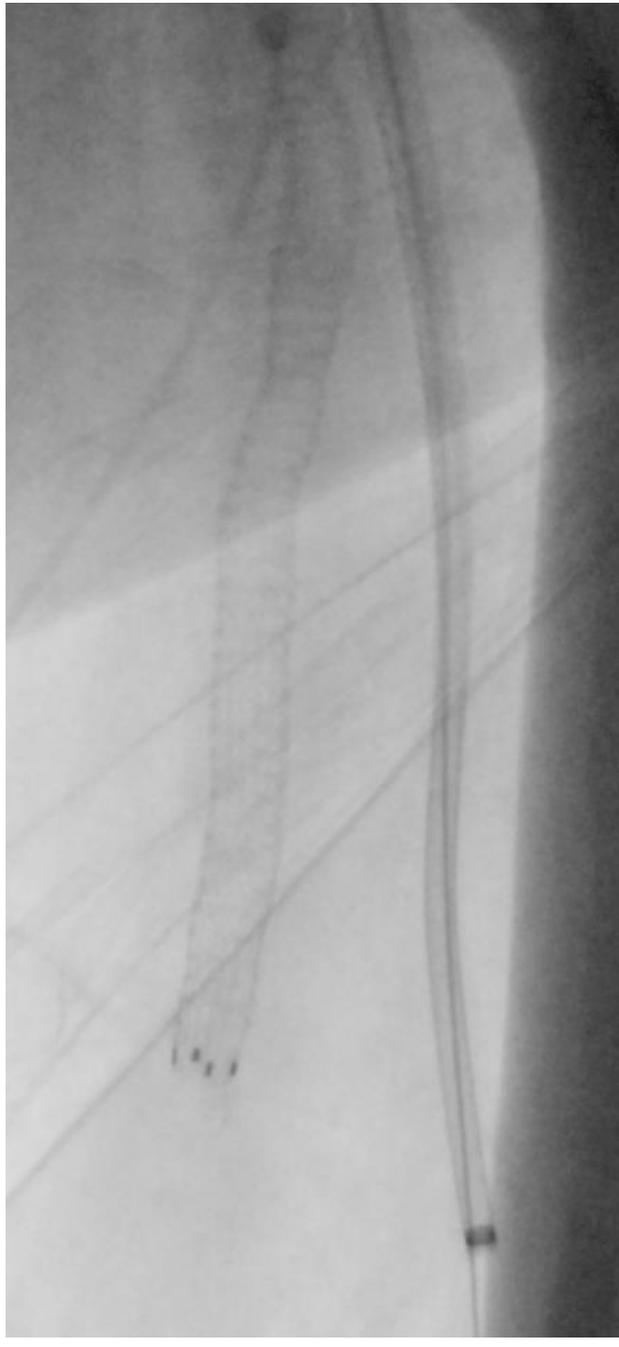

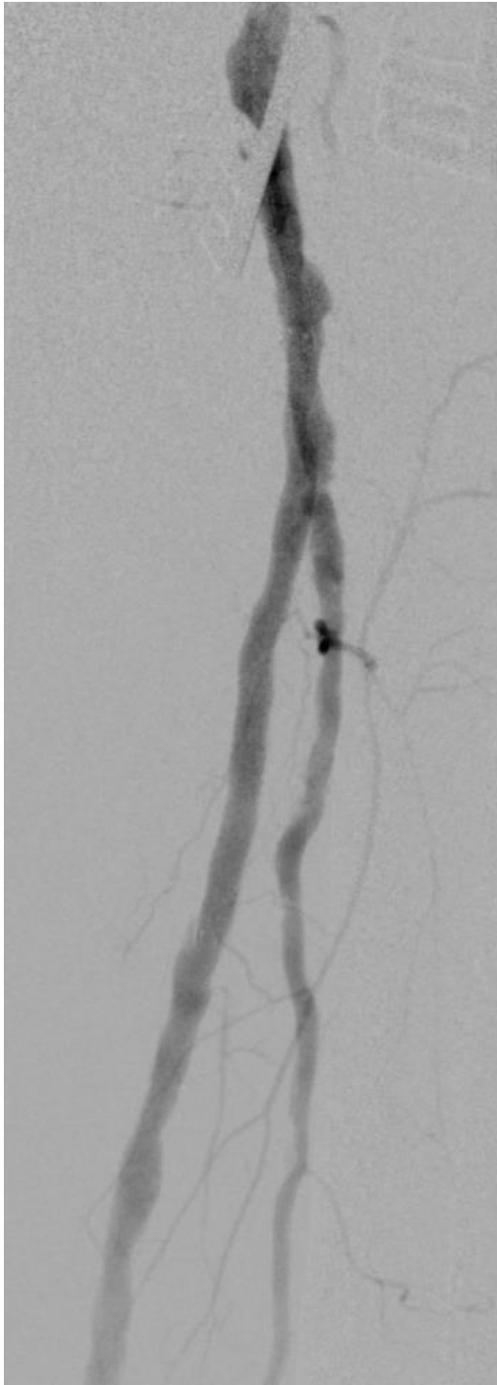

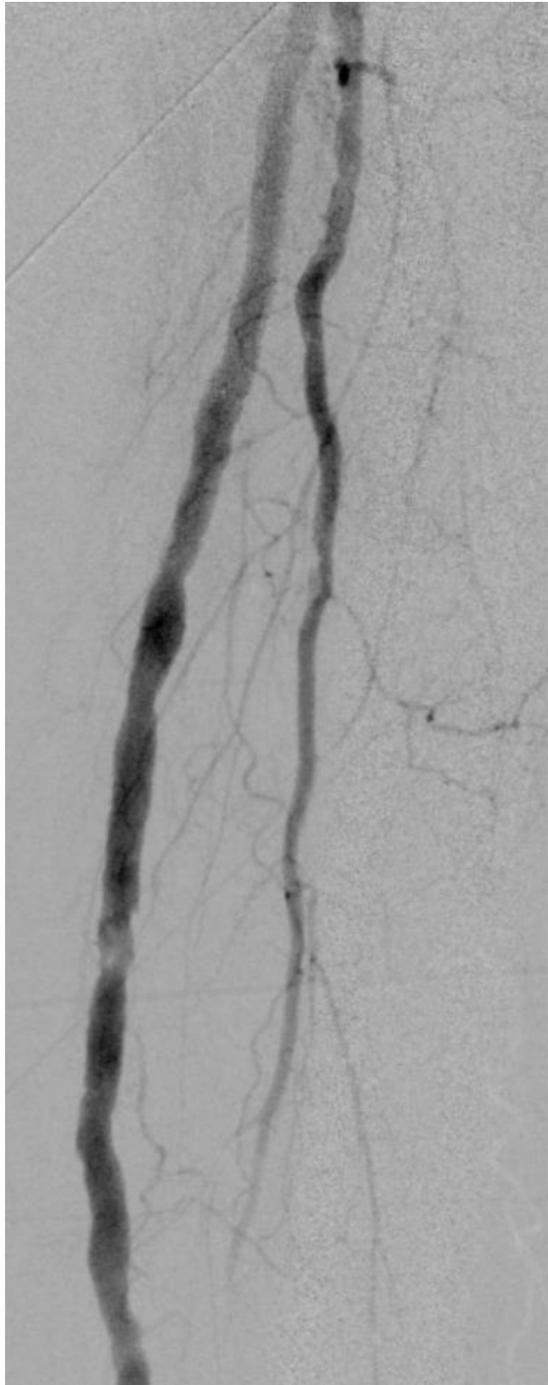

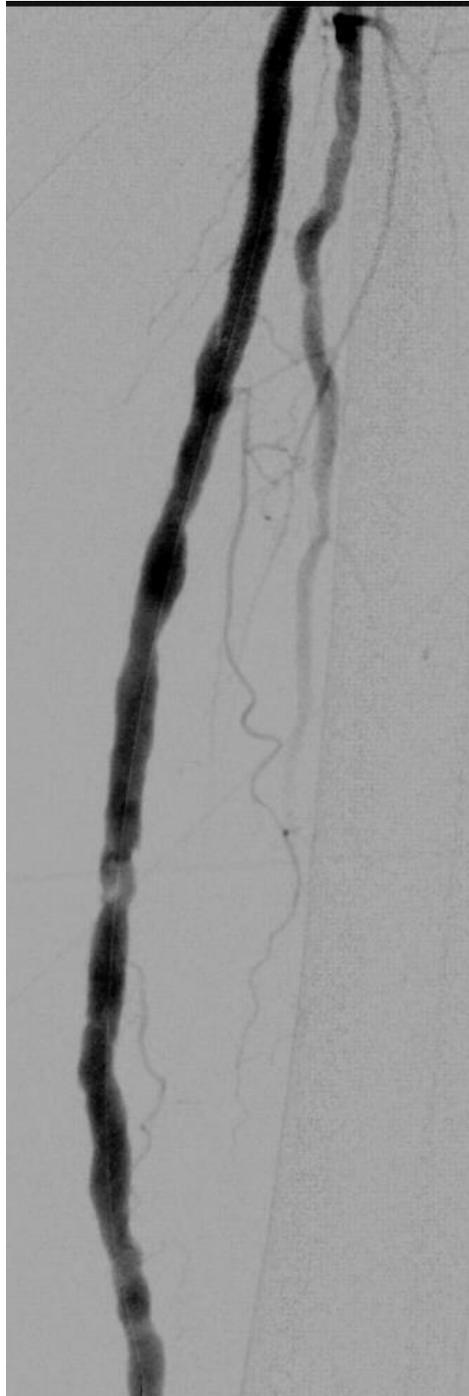

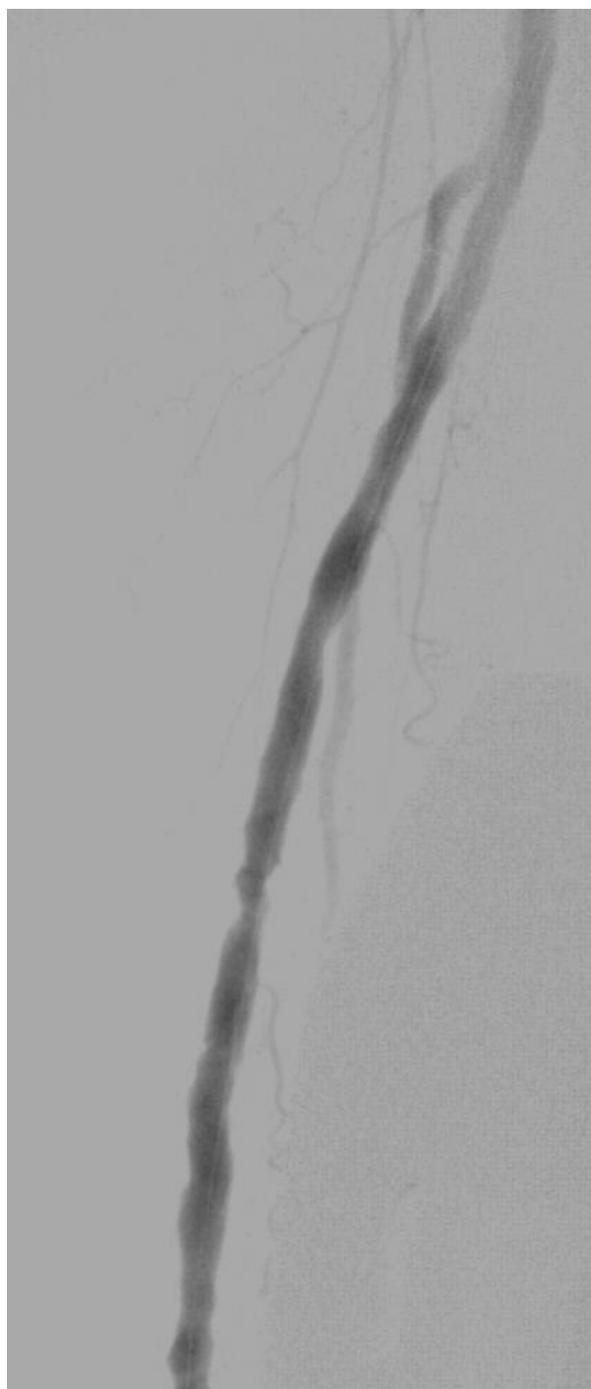

CASE 2

Female, 65 y.o.

- Atrial fibrillation
- Hypertension
- PAOD: previously multiple left SFA + pop. A. PTA
PAOD Ruth 5
- 11.04.2022: fem-PTA bypass (in situ saphenous vein)

18.04.2022:

Left limb acute pain (distal embolization?)

EMBOLECTOMY

18.04.2022:

Bypass and posterior tibial a. occlusion



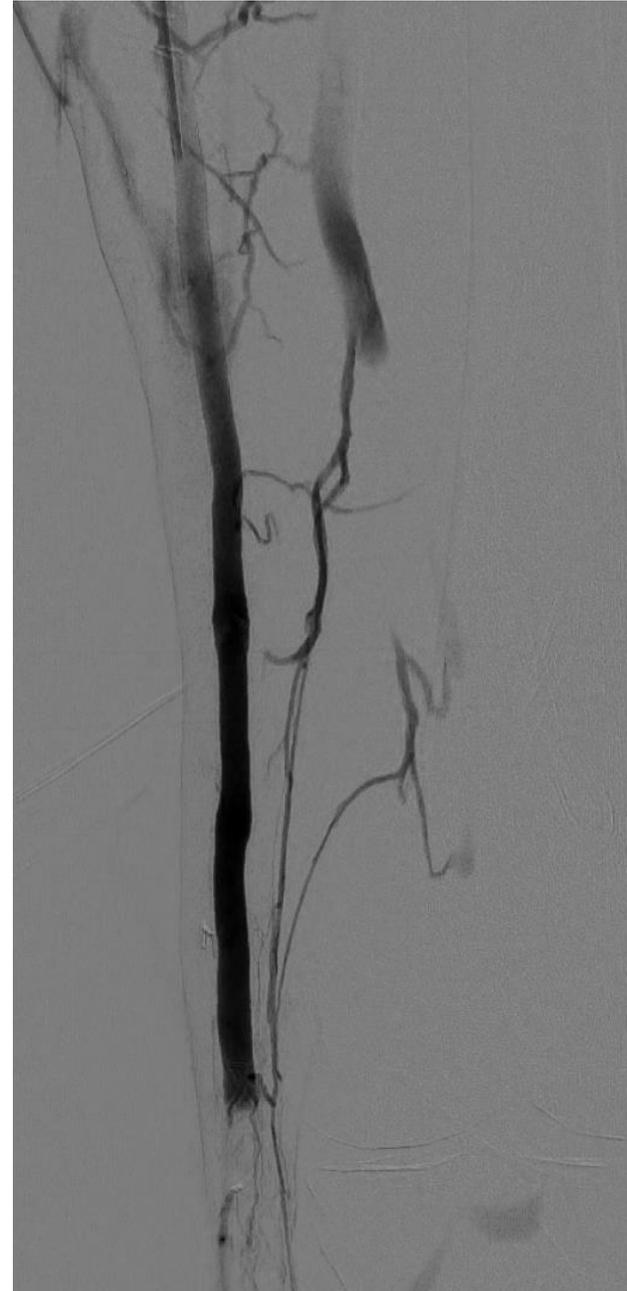

LIGHTNING 7 ONE SINGLE PASSAGE

